Case report

DOI: 10.5455/2349-2902.isj20150532

Appendicular band syndrome mimicking appendicular mass in an adult

Amol Deshpande, Swapnil Madankar*, Vijay Kawalkar, Vijay B. Kanake

Sanjeevan Multispecialty and Research Center, Yavatmal, Maharashtra-445001, India

Received: 22 January 2015 Accepted: 08 February 2015

*Correspondence: Dr. Swapnil Madankar,

E-mail: spmadankar@gmail.com

Copyright: © the author(s), publisher and licensee Medip Academy. This is an open-access article distributed under the terms of the Creative Commons Attribution Non-Commercial License, which permits unrestricted non-commercial use, distribution, and reproduction in any medium, provided the original work is properly cited.

ABSTRACT

Appendicular band syndrome is an exceedingly rare surgical emergency that may lead to intestinal obstruction and strangulation. We report a case of 28 years old male who presented with acute intestinal obstruction with a mass in right iliac fossa (RIF). At exploration, an inflamed appendix had entrapped a loop of terminal ileum leading to its strangulation and gangrene. The appendectomy and resection of gangrenous gut were done with ilio-ileal anastomosis.

Keywords: Appendicular band, Knot, Appendicular mass, Strangulation

INTRODUCTION

Appendicular band syndrome also called as appendicular knot or appendicular tie is an extremely rare surgical entity. About 11 cases are reported so far. ¹⁻⁷ It usually presents with intestinal obstruction. The gut entrapped by the appendix, acting as an entrapping band, may strangulate leading to gangrene; if not intervened early. ³⁻⁷ We herein report a case of appendicular band syndrome who presented with signs of intestinal obstruction and a palpable mass in RIF that stimulated appendicular mass.

CASE REPORT

A 28 years old male presented with abdominal distention, constipation and bilious vomiting for three days. There was a history of irritability and fever a week before presenting to us. On examination, the patient was febrile (temp 100F) with tachycardia (pulse 140/min) and

dehydrated. Abdomen was distended with visible bowel loops. A mass was palpable in RIF with tenderness and guarding in lower abdomen. A digital rectal examination yielded empty rectum. X-ray abdomen erect showed a complete cut off sign indicating intestinal obstruction. Ultrasound abdomen depicted excessive gaseous shadows in the lower abdomen laboratory test showed Hb 10 gm/dl and WBC count of 22,000 cu.mm with 80 % of neutrophils. A diagnosis of appendicular mass or abscess with bowel obstruction was made. The patient was optimized for operation. At operation the vermiform appendix was found encircling the loop of terminal ileum like a band. The tip of appendix was adherent with the caecum; the entrapped Ileum was gangrenous. The tip of ileum which was inflamed freed from the caecum and appendectomy performed. The gangrenous ileum was resected and ilio-ileal anastomosis was done. The postoperative recovery was uneventful. The patient was maintained on regular follow-up.



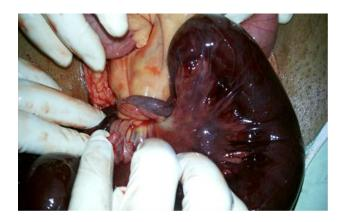

Figure 1: Appendicular knot with gangrenous bowel loops.



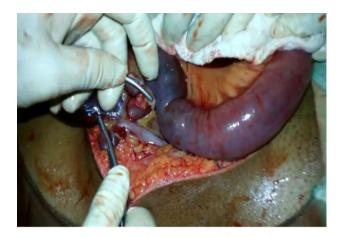

Figure 2: Appendix cut at mid shaft to relieve obstruction.

DISCUSSION

Appendicular band syndrome is reported in neonate, children as well as adults.1-7 It is not clear how the appendix entraps forming a band or tie. The tip of a long appendix is usually found adhered to caecum, retroperitoneum, mesentery of ileum, or rarely ileum itself thus forming a potential space where a loop of bowel May entrap.³ Acute inflammation of the appendix is probably the inciting event of this band formation. The appendix itself may be acutely inflamed, perforated especially at the tip or it may be completely gangrenous. This entrapment not only results in intestinal obstruction and strangulation of the entrapped bowel but it can also result in ischemia of appendix itself due to compression. Chintamani et al.⁶ reported a case where gangrenous appendix was forming a knot around a loop of ileum. In their case, the entrapment might have resulted in compression-strangulation of the appendix as otherwise

the appendix must be extensively inflamed if appendicitis had led to the gangrenous appendix.

The reported complications are intestinal obstruction, volvulus, strangulation of the small bowel and strangulation of the appendix itself.¹⁻⁷ In our case the presentation was also with intestinal obstruction but a mass in RIF simulated an appendicular mass. The gangrenous, entrapped, distended, and tense loop of ileum was palpable as a mass. In majority of the cases this entity is diagnosed at operation. If the entrapped bowel is not compromised, appendectomy is the only treatment required for unraveling the tie.^{2,6,7} In case of compromised loop³ as in the index case resection is needed.

To summarize, appendicular tie syndrome is an extremely rare surgical emergency, which may lead to bowel necrosis if treated promptly.

Funding: No funding sources Conflict of interest: None declared Ethical approval: Not required

REFERENCES

- 1. Menon T, Martin RJ, Cameron D, Rao S. Appendicular tie syndrome. Australas Radiol. 2007; 51(1):B133-6.
- Sarkis P. Perforated appendix in neonate with intestinal obstruction. J neonate surgery. 2013;2(2): 24
- 3. Assenza M, Ricci G, Bartolucci C, Modini C. Mechanical small bowel obstruction due to inflamed appendix wrapping around the last loop of ileum. G Chir. 2005;26(6/7):261-6.
- 4. Yang AD, Lee CH. Appendico-ileal knotting resulting in close loop obstruction in a child. Paediatr.Radiol. 2002;32(12):879-81.
- Bose SN, Talwar BL. Appendicitis causing acute intestinal obstruction with strangulation. Aust NZ J Surg. 1973;43(1):56-7.
- 6. Chintamani, Khanna J. Appendicular Knot An Exceptionally rare "Two in One Case" of Acute Abdomen.Saudi J Gastroenterol. 2011;17(5):368.
- 7. Bilal M, Mohammed S. Appendicular band syndrome simulating appendicular mass in a child. APSP J Case Rep. 2014;5(3):21.

DOI: 10.5455/2349-2902.isj20150532 **Cite this article as:** Deshpande A, Madankar S, Kawalkar V, Kanake VB. Appendicular band syndrome mimicking appendicular mass in an adult. Int Surg J 2015;2:281-2.