# **Original Research Article**

DOI: http://dx.doi.org/10.18203/2349-2902.isj20195603

# Retro rectus mesh repair for umbilical hernia in adults: a study of 50 cases

## Ketan Vagholkar\*

Department of Surgery, D.Y. Patil University School of Medicine, Navi Mumbai, Maharashtra, India

**Received:** 28 September 2019 **Revised:** 05 December 2019 **Accepted:** 06 December 2019

## \*Correspondence:

Dr. Ketan Vagholkar,

E-mail: kvagholkar@yahoo.com

**Copyright:** © the author(s), publisher and licensee Medip Academy. This is an open-access article distributed under the terms of the Creative Commons Attribution Non-Commercial License, which permits unrestricted non-commercial use, distribution, and reproduction in any medium, provided the original work is properly cited.

#### **ABSTRACT**

**Background:** Umbilical hernia is one of the most commonly encountered hernia in surgical practice. A variety of repairs have been tried our ranging from open to laparoscopic. However controversy still persists as to which type of repair is the gold standard for umbilical hernia. Open technique comprises of the onlay mesh repair which is known to develop a variety of complications. Even laparoscopic approach also has failure rates as well as local complications. The aim of the study was to evaluate the surgical outcome of open retro rectus mesh repair for adult umbilical hernias. **Methods:** 50 consecutive cases of umbilical hernia were repaired by open technique with retro rectus placement of mesh.

**Results:** There were no local complications or any recurrence in any of the fifty patients.

**Conclusions:** Retro rectus placement of mesh in open repair of umbilical hernia in adults is a safe and effective modality of treatment.

Keywords: Umbilical hernia, Laparoscopic repair, Retro rectus mesh repair

## INTRODUCTION

Repair of umbilical hernia is one of the most common general surgical procedures performed.<sup>1</sup> Onlay mesh placement was one of the commonest way of treating this hernia prior to the advent of laparoscopic approach. However the morbidity and recurrence after either of these repairs became quite common thereby increasing the necessity to develop a safe and strong repair technique.<sup>2</sup> The aim of the study was to evaluate the surgical outcome of retro rectus (muscular) mesh repair for umbilical hernia in adults.

## **METHODS**

The study was carried out in a single surgical unit of D.Y. Patil Hospital and Research centre in Navi Mumbai in the

period from September 2017 to August 2019. The study protocol was discussed and prior approval of the hospital ethics committee was sought before commencing the study. All adult patients (age above 18 years) clinically diagnosed as umbilical hernia including those with well controlled medical co morbidities if present were included in the study. Patients with strangulated umbilical hernias (devitalized omentum or bowel) were excluded from the study. Every patient was admitted one day prior to the surgery. On admission to hospital a detailed completed which included was demographic data, co morbidities, medical treatments for co morbidities and details of the defect. Written informed consent both for inclusion in the study and for surgery was sought after detailed discussion with the patient. All patients who underwent surgery were given perioperative antibiotics comprising of three intravenous doses of one gram ceftriaxone that is preoperatively, immediately after completion of surgery and eight hours after surgery. All procedures were performed under general anaesthesia. Drain if kept, removal was done after 48 hours and patient discharged thereafter. Patients were called for skin staple removal on the tenth postoperative day. All the events during the postoperative course were recorded. Results were analysed in percentages.

## Surgical approach

A vertical incision extending one inch above the umbilicus to one inch below the umbilicus, curving around the umbilicus with a view to save the umbilicus was made. In cases where the hernia was irreducible causing ballooning of the umbilicus, the umbilicus was included in the vertical elliptical incision and excised (Figure 1). In majority of cases the umbilicus was saved. The umbilicus was carefully dissected free from the underlying adherent hernia sac taking utmost care not to damage the umbilical skin. The sac was then dissected all around up to the neck which was identified as a thick fibrous ring (Figure 2). The sac was opened and contents were reduced after careful adhesiolysis (Figure 3). The contents were reposited into the abdomen. The sac was then closed with a continuous 2-0 vicryl stitch (Figure 4). Two vertical incisions were made one on either side of the midline about 1.5 cm from the midline extending one and half inches above as well as below the extent of defect. Flaps were created from the anterior rectus sheath which was incised vertically (Figure 4). The medical flap was approximated in the midline by a continuous 1-0 polypropylene stitch (Figure 5). A retro rectus space was created by blunt gauze dissection to accommodate the mesh on either side of the midline. A polypropylene mesh was tailor cut to the size of the created retro rectus space and placed on the newly created midline and extending one and half inches vertically and two and half inches horizontally into the retro rectus space beyond the closed peritoneal defect (Figure 6). The mesh was fixed with interrupted 2-0 polypropylene stitches both in the midline and laterally on either sides to keep it stretched over the newly created midline. The rectus muscles were approximated in the midline by interrupted 2-0 vicryl stitches thereby covering the mesh significantly. A negative suction drain was placed over the mesh and brought out through a separate incision and fixed. The lateral flaps of the anterior rectus sheath were approximated in the midline with interrupted horizontal mattress sutures taken by 1-0 polypropylene thereby enclosing the mesh completely (Figure 7). Subcutaneous layer was approximated by interrupted 2-0 vicryl stitches. A thorough saline lavage was given to the subcutaneous layer prior to approximating the skin. The skin was approximated by staples. Drain was removed 48 hours after surgery and patient discharged after drain removal. Skin staple removal was done on the tenth postoperative day. An abdominal binder was advised for twelve weeks. Patients were followed up for six months from surgery.



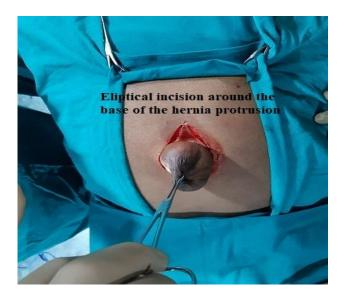

Figure 1: Elliptical incision around the base of the hernia protrusion.

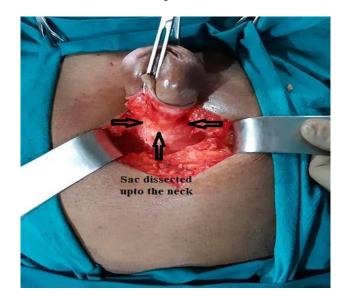

Figure 2: Sac dissected upto the neck.



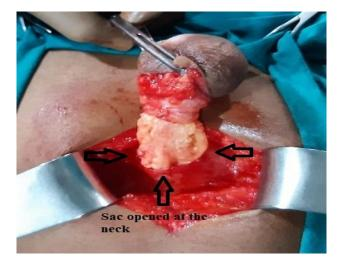

Figure 3: Sac opened at the neck.

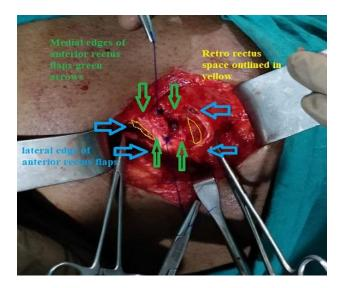

Figure 4: Flaps created from the anterior rectus sheath.

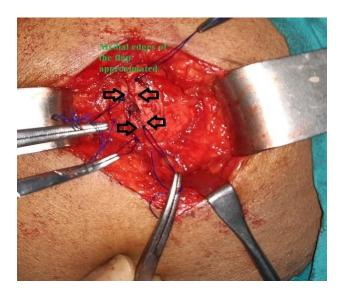

Figure 5: Medial flaps approximated in the midline.

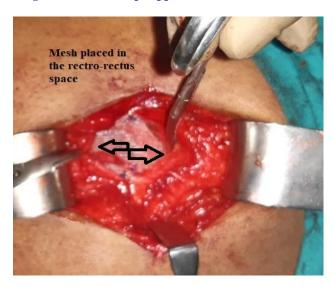

Figure 6: Mesh placed in the retro-rectus space.

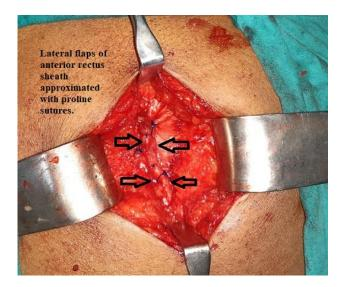

Figure 7: Completion of repair by approximating the lateral flaps.

## **RESULTS**

Fifty patients who underwent retro rectus mesh repair for umbilical hernia were studied prospectively. The results were studied and analysed. The mean age of patients was 44.8±SD of 5.4 yrs (range 34-58). There were 42 females and 8 males who underwent hernia repair (Table 1). The mean BMI was 27.5 (range 24-30). Twelve patients had diabetes, nine had hypertension, eight had ischaemic heart disease and two had ascites. Eight patients had all three comorbidities together (diabetes, hypertension and ischaemic heart disease) (Table 2). Forty patients had reducible umbilical hernia while 10 had an irreducible hernia necessitating umbilical excision (Table 3). The mean stay in hospital was 5 days (range 3-7 days). No postoperative complications were encountered. None of the patients had seromas or wound infections. None of the patients had any pain syndromes. Mean follow up was 6 months. There was no recurrence.

**Table 1: Sex distribution.** 

Male	Female	Total
N (%)	N (%)	N (%)
8 (16)	42 (84)	50 (100)

Table 2: Co morbidities.

Diabetes	Hypertension	IHD	DM/HT/IHD combined	Ascites
4	1	0	8	2

**Table 3: Pattern of presentation.** 

Reducible	Irreducible
N (%)	N (%)
40 (80)	10 (20)

#### **DISCUSSION**

The incidence of umbilical hernia in adults continues to escalate. With increasing obesity especially in urban population the condition is assuming epidemic proportions. A multitude of techniques have been described for repair of umbilical hernias but none of them can be considered to be a gold standard. Therefore the process of evolving a good technique continues.<sup>1,2</sup>

Advancing age leads to weakening of tissues especially in the periumbilical region. This leads to the development of defects in the intersecting fibers of the linea alba in juxta position to the umbilical cicatrix.<sup>3</sup> Protrusion of preperitoneal fat is followed by development of a hernial sac. As the defect widens the sac becomes bigger and various peritoneal contents find their way into the sac. The commonest is onentum followed by small intestines.<sup>4</sup> Even the large intestine has been encountered in an umbilical hernia.<sup>5</sup> Since the neck of the sac is extremely narrow the chances of incarceration are very high.<sup>5</sup> Hence prompt surgical intervention is necessary. In the present study the mean age of the patient was 44.8 years.

Sex of the patient is also a very important contributory factor.<sup>2</sup> In the present study, out of 50 patients 42 were females. Females are more prone to the development of an umbilical hernia. This is usually due to the weakening and laxity caused by stretching of body wall tissues during pregnancy. The incidence is high in multiparous women.<sup>5</sup>

Obesity is very important contributory factor.<sup>2,3</sup> In the present study the mean BMI was 27.5. High BMI is associated with the development of hernias especially in the midline. Increasing deposition of fat leads to weakening of the musculo aponeurotic structures thereby predisposing to hernias. In addition to this, the increased mass of omental fat also causes a persistently raised intraabdominal pressure which adds to the pathogenesis of a hernia. Obesity also has a negative outcome on the surgical repair. The chances of recurrence are quite high. However in the present study there was no recurrence despite a few patients with high BMI being operated.<sup>5</sup>

Medical co morbidities continue to pose impediments in the smooth recovery and positive outcome after surgical repair. <sup>5,6</sup> Diabetes, hypertension and ischemic heart disease are the common co morbidities. In the present study diabetes, hypertension and ischaemic heart disease were commonly encountered. Ascites was present in two patients. However none of the patients with medical co morbidities developed any complications. Thyroid dysfunction may also be commonly encountered. However in the present study none of the patients had any thyroid dysfunction.

The traditional Mayo's repair was practised for many years. <sup>7,8</sup> This involved horizontal double breasting of the flaps at the site of the defect. However the recurrence rate

with this technique remained quite high which paved the road for mesh repair. Open mesh repair involves closure of the defect after herniotomy to be followed by onlay mesh placement. However since the mesh lies in the subcutaneous plane, the complication rate is high. The incidence of seromas and surgical site infections is also high. This leads to a high incidence of mesh infection and recurrence of the hernia. The presence of a mesh in the subcutaneous tissues gives a discomforting sensation of a foreign body. Migration of the mesh has also been described leading to recurrence.

Laparoscopic repair of umbilical hernia is also practised commonly.<sup>6</sup> The mesh is placed from within the peritoneal cavity and fixed with tacks. The technique has many disadvantages. Pain due to the tacks is a common complication. Pain is intractable and neuralgic in nature. Very few remedies provide relief to such patients. Tacks can also loosen leading to falling of the mesh. This causes exposure of the adherent side of the mesh to the peritoneal contents namely the bowel leading to dense adhesions. This could eventually lead to adhesive intestinal obstruction. The external lax skin over the hernia is left unaltered thereby yielding a poor cosmetic outcome. Therefore in totality laparoscopic approach does not confer any great advantage.<sup>7-9</sup>

The technique practised in the present study is based on the assumption that the midline is deficient and weak. Hence there is a need to recreate a new midline from the adjacent strong aponeurotic structures and reinforce the new midline with a mesh taking into consideration that even the aponeurosis could be weak. The umbilicus is safely dissected off the underlying hernia sac without damaging it. The hernia sac is dissected all around upto the neck and then opened. Defining the defect in body wall is extremely important for determining the extent of recreation of the new midline. The anterior rectus sheath is incised on either side of the midline about 1.5 cms from the midline. The vertical extent of the incision extends 1.5 inches above and below the borders of the defect. <sup>10</sup>

These flaps are then approximated in the midline with a continuous non-absorbable suture. This now becomes the new midline. The rectus muscles on either side are freed from their posterior attachments to create a retro rectus space. The extent of the space is defined by the size of the original defect to be reinforced. The polypropylene mesh is then tailor cut to the size of the retro rectus space created and fixed in the midline and laterally to ensure uniform stretching of the mesh over the newly created midline and laterally. Since there is significant dissection at this level the chances of formation of a seroma are very high. Hence a 12Fr negative suction tube is placed over the mesh and brought out through a separate incision. The rectus muscles are then medialized and approximated in the midline by a few absorbable sutures. This has an advantage that the mesh is covered to a significant extent. 11 The lateral cut edges of the anterior rectus

sheath from either side are then approximated in the midline with interrupted horizontal mattress sutures. A thorough saline lavage is given followed by approximation of the subcutaneous tissues. Special care should be taken to ensure that the umbilicus is fixed properly and symmetrically in its original place. Skin is usually approximated with staples. The drain was removed after 48 hours and skin staples on the tenth postoperative day. There were no seromas, pain syndromes or any surgical site infections. Patients can be discharged from hospital after drain removal. The mean follow up in the present study was 6 months. There was no recurrence.

The repair described and practised in this study has sound anatomical basis. A new midline is created from the rectus sheath. This is again reinforced with a mesh. The mesh again is well protected by the closure of the flaps. So effectively there are three layers which now offer protection at the original site of the hernia. Hence the chance of recurrence is very less. This technique is safe and provides a very good success rate for umbilical hernia repair. It is also quite cost effective as compared with the laparoscopic repair. <sup>12</sup>

#### **CONCLUSION**

Intermediate or retro rectus mesh repair for umbilical hernia in adults is a very safe and effective way for treating umbilical hernias.

## **ACKNOWLEDGEMENTS**

I would like to thank the Dean of D.Y. Patil University school of Medicine for allowing me to publish the study. I would also like to thank Parth Vagholkar for his help in typesetting the manuscript.

Funding: No funding sources Conflict of interest: None declared

Ethical approval: The study was approved by the

Institutional Ethics Committee

#### **REFERENCES**

- 1. Courtney CA, Lee AC, Wilson C, O'Dwyer PJ. Ventral hernia repair: a study of current practice. Hernia. 2003;7:44-6.
- Velasco M, Garcia-Ureña MA, Hidalgo M, Vega V, Carnero FJ. Current concepts on adult umbilical hernia. Hernia. 1999;3:233-9.
- 3. Arroyo A, García P, Pérez F, Andreu J, Candela F, Calpena R. Randomized clinical trial comparing suture and mesh repair of umbilical hernia in adults. Br J Surg. 2001;88:1321-3.
- 4. Berrevoet F, D'Hont F, Rogiers X, Troisi R, de Hemptinne B. Open intraperitoneal versus retromuscular mesh repair for umbilical hernias less than 3 cm diameter. Am J Surg. 2011;201:85-90.
- 5. Vagholkar K, Joy N, Chandrashekhar S, Rao P, Chitalia D, Sahoo A. Colonic incarceration in an adult umbilical hernia: case report and review of literature. Int Surg J. 2019;6(9):3371-4.
- Sarela AI. Controversies in laparoscopic repair of incisional hernia. J Minim Access Surg. 2006;2:7-11.
- 7. Rhemtulla IA, Fischer JP. Retromuscular Sublay Technique for Ventral Hernia Repair. Semin Plast Surg. 2018;32(3):120-6.
- 8. Helgstrand F, Jørgensen LN, Rosenberg J, Kehlet H, Bisgaard T. Nationwide prospective study on readmission after umbilical or epigastric hernia repair. Hernia. 2013;17:487-92.
- Vagholkar K, Pawanarkar A, Vagholkar S, Iyengar M, Pathan S. Incarcerated umbilical port site hernia. Int Surg J. 2016;3:1009-11.
- 10. Aslani N, Brown CJ. Does mesh offer an advantage over tissue in the open repair of umbilical hernias? A systematic review and meta-analysis. Hernia. 2010;14:455-62.
- 11. Courtney CA, Lee AC, Wilson C, O'Dwyer PJ. Ventral hernia repair: a study of current practice. Hernia. 2003;7:44-6.
- 12. Ramirez OM, Ruas E, Dellon AL. "Components separation" method for closure of abdominal-wall defects: an anatomic and clinical study. Plast Reconstr Surg. 1990;86(03):519-26.

**Cite this article as:** Vagholkar K. Retro rectus mesh repair for umbilical hernia in adults: a study of 50 cases. Int Surg J 2020;7:49-53.