Case Report

DOI: http://dx.doi.org/10.18203/2349-2902.isj20181151

Mediastinal malposition of catheter after venous cut down

Md. Imran Nasir^{1*}, Rekha Gupta², Sanjay Gupta¹, A. K. Attri¹

¹Department of General Surgery, ²Department of Radiodiagnosis, Govt Medical College and Hospital, Chandigarh, India

Received: 06 February 2018 **Accepted:** 07 March 2018

*Correspondence: Dr. Md. Imran Nasir,

E-mail: imran9594@gmail.com

Copyright: © the author(s), publisher and licensee Medip Academy. This is an open-access article distributed under the terms of the Creative Commons Attribution Non-Commercial License, which permits unrestricted non-commercial use, distribution, and reproduction in any medium, provided the original work is properly cited.

ABSTRACT

Central venous catheterization is one of the very essential tool of modern intensive care. Apart from monitoring the critically ill patient, it helps in administration of antibiotics, parenteral nutrition, chemotherapy, fluids and drug delivery. Peripheral inserted central catheter (PICC) by surgically isolating basilic vein or venous cut down, is considered one of the safe technique to access central veins. The advantage of this procedure is that traumatic complications like pneumothorax, hemothorax and arterial puncture are less as compared to directly placing central catheters. Malposition (intracaval or extracaval) is one of the commonly encountered complication associated with central venous catheterization. Extracaval is rarely encountered and there are isolated case reports in the literature where catheter tip is found outside the central vein into the surrounding structures. Knowledge of such complications is important else these remain unrecognized resulting in delayed treatment and poor outcome. Here, we report a unique case, wherein tip of infant feeding tube inserted from basilic vein was found in anterior mediastinum resulting bilateral hemothorax and pleural effusion.

Keywords: Catheter malposition, Venous cutdown

INTRODUCTION

Central venous catheterization is one of the very essential tool of modern intensive care. Apart from monitoring the critically ill patient, it helps in administration of antibiotics, parenteral nutrition, chemotherapy, fluids and drug delivery. Peripheral inserted central catheter (PICC) by surgically isolating basilic vein or venous cut down, is considered one of the safe technique to access central veins. The advantage of this procedure is that traumatic complications like pneumothorax, hemothorax and arterial puncture are less as compared to directly placing central catheters. Malposition (intracaval or extracaval) is one of the commonly encountered complication associated with central venous catheterization. Extracaval is rarely encountered and there are isolated case reports in the literature where catheter tip is found outside the

central vein into the surrounding structures.² Knowledge of such complications is important else these remain unrecognized resulting in delayed treatment and poor outcome. Here, we report a unique case, wherein tip of infant feeding tube inserted from basilic vein was found in anterior mediastinum resulting bilateral hemothorax and pleural effusion.

CASE REPORT

A 58-year female, diagnosed as a case of mucinous cystadenoma of the pancreatic body and tail underwent distal pancreatectomy with splenectomy. On post-operative day (POD) 2, patient had tachypnea, tachycardia for which she was shifted to ICU. On auscultation there were bilateral crepitations. Chest X ray revealed bilateral pleural effusion. Compression Doppler

was also done to rule out deep vein thrombosis and was found to be negative. Fluid overload was suspected, and she was managed accordingly. As patient condition did not improve, right basilic venesection was done on POD 3, using infant feeding tube 8 Fr, for central venous pressure monitoring and fluid and drugs administration. On POD 5, CXR showed bilateral moderate pleural effusion (Figure 1).

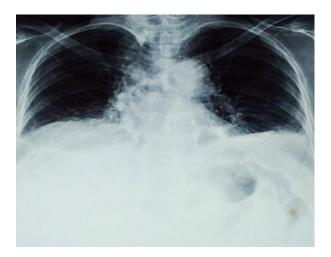

Figure 1: Bilateral pleural effusion (POD 5).

To alleviate respiratory symptoms of the patient, an intercostal drainage tube (ICD) was put on right side which drained 1000ml serous fluid on insertion and a total of 1350ml in 24 hours. After this, respiratory distress improved, and pleural effusion decreased. Patient again developed shortness of breath on POD 7 and repeat CXR showed significant effusion, now on left side, hence another ICD was put (Figure 2).

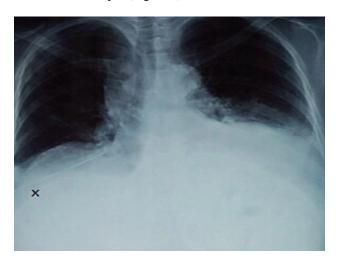

Figure 2: Left pleural effusion and ICD on right side (POD 7).

On POD 8, right and left ICDs drained 830ml and 700ml fluid respectively. The ICDs kept draining large amounts of serous fluid bilaterally and condition of patient further deteriorated. On POD 10, patient was given plasma and packed cells as haemoglobin level was low (9gm/dl on

POD 7) thinking that fluid loss could be because of hypoproteinaemia. On POD 11, ICDs started draining serosanguinous fluid from bilateral chest tubes. Contrast enhanced CT of chest and abdomen was therefore, done to evaluate the cause of bleeding. Intravenous contrast was injected from venesection site was found to be spilling into the anterior mediastinum (Figure 3, 4). Venesection catheter was blocked and left as such. It was not removed because of unstable condition of the patient and fear of bleed from puncture site. Despite best efforts, patient died on POD 13, probably because of ongoing mediastinitis.

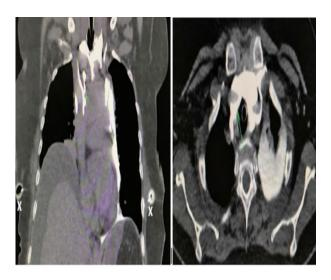

Figure 3: CECT chest showing leakage of contrast in the mediastinum and pleural cavities.

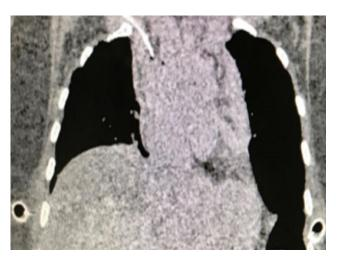

Figure 4: CECT (coronal section) showing tip of catheter in anterior mediastinum.

DISCUSSION

To establish central venous access, both basilic venesection and direct central line insertion are widely used techniques with their own complications; cutdown being limb threatening while central line insertion can be life threatening. Yet these procedures are performed very

commonly as their benefits overweigh the complications when performed meticulously. The advantage of cutdown is that it is relatively easier and open approach, as compared to central line insertion which is blind particularly when ultrasound is not available. Complications associated with central venous catheterisation are divided into three groups: mechanical, infectious, and thrombotic. Prior studies have reported rates of mechanical complications such as arterial puncture, malpositioning, pneumothorax, hematoma or haemothorax occur in 5% to 19% of catheter attempts. Infectious complications in 5% to 26% of catheter attempts and thrombotic complications in 2% to 26%.³

Malposition of catheter is a common complication and reported incidence varies from 2-5%.2,4 Although, catheterisation through right internal jugular vein is preferred because of its relatively straight course but subclavian catheterisation is done more commonly because of large calibre of vein and fixed course. Ideally the tip of central catheters should be at the level of midlower superior vena cava to cavoatrial junction. Serious consequences can occur if there is any malposition of the tip.5 Malpositioned catheter tip can be found in right atrium, left brachiocephalic vein, inferior vena cava, right pulmonary artery, azygous veins, vertebral vein and internal mammary vein and very rarely in the extracaval structures like mediastinum, pleura, pericardium, esophagus or trachea.² Cannulation of right subclavian vein is associated with high risk of malposition (9.1%) compared with right internal jugular vein (1.4%).6 Various factors like vein tortuosity, acute angulations of the vessels, congenital anatomic variations and venous stenosis, have been identified which increase the chances of malposition. Technical factors include kinking of the guidewire, inadvertent entry of guide to other vein and use of excessive force during manipulation of guide wire or catheter.³ In the patient because the feeding tube was advanced from the basilic vein to the SVC. Injury to the SVC during manipulation of the catheter may have resulted in malpositioning of the tip in the mediastinal space. Hemothorax and pleural infusion may have resulted from infusion of fluid and blood through the catheter.

Despite extensive search of English literature, we could find only a few case reports where misplaced catheter tip is found in anterior mediastinum or pleura. Turi et al found accidental placement of catheter in anterior mediastinum on during routine postoperative head computed tomography scan. Kosmadakis et al reported a case of bilateral pleural effusion with mediastinal hematoma following misplaced tip of hemodialysis catheter in anterior mediastinum. Leang et al and Kumar et al reported misplaced catheter in the pleural space. Author could not find any case report of mediastinal placement of feeding tube through basilic vein.

To ensure correct placement of catheter tip several techniques have been advised like ultrasound or

fluoroscopic guided cannulation, continuous electrocardiographic monitoring of shape and size of P wave as the catheter is advanced, central venous pressure tracing, routine chest radiography before catheter use. One should also suspect misplacement of catheter if there is absence of low pressure, non-pulsatile, dark, deoxygenated blood aspirate from all the lumens of the catheter. However, none of these can absolutely rule out misplacement. High degree of suspicion is therefore required to detect misplacement of catheter and to avoid its associated complications. Cross sectional CT is the best imaging modality to identify the site of central catheters.4,5,11

CONCLUSION

Although central venous catheters are increasingly used in routine practice for various indication. It is associated with significant risk of complications like misplacement, which can be life threatening. High degree of suspicion is required to detect such complications. CT should be immediately performed if there is slightest change in clinical condition of the patient after catheter insertion.

Funding: No funding sources Conflict of interest: None declared Ethical approval: Not required

REFERENCES

- 1. Amerasekera SS, Jones CM, Patel R, Cleasby MJ. Imaging of the complications of peripherally inserted central venous catheters. Clin Radiol. 2009;64:832-40.
- 2. Wang L, Liu ZS, Wang CA. Malposition of Central Venous Catheter: Presentation and Management. Chin Med J. 2016;129:227-34.
- 3. Eisen LA, Narasimhan M, Berger JS, Mayo PH, Rosen MJ, Schneider RF. Mechanical complications of central venous catheters. J Intensive Care Med. 2006; 21:40-6.
- 4. Kela M, Munde H, Raut S. Accidental placement of central venous catheter into internal mammary vein: A rare catheter malposition. Ann Card Anaesth. 2017;20:477-8.
- 5. Gibson F, Bodenham A. Misplaced central venous catheters: applied anatomy and practical management. BJA. 2013;110:333-46.
- 6. Pikwer A, Baath L, Davidson B, Perstoft I, Akeson J. The incidence and risk of central venous catheter malpositioning: a prospective cohort study in 1619 patients. Anaesth Intensive Care. 2008;36:30-7.
- 7. Turi G, Tordiglione P, Araimo F. Case report: anterior mediastinal central line malposition. Anesth Analg. 2013;117:123-5.
- 8. Kosmadakis G, Correia Eda C, Carceles O, Somda F, Bros C, Aguilera D. Mediastinal malposition of a left jugular tunneled hemodialysis catheter with bilateral hemothorax and pneumo-hemo-

- mediastinum. Saudi J Kidney Dis Transpl. 2015;26:786-9.
- 9. Leang LT. Intrapleural central venous catheter malposition. Med J Malaysia 1989;44(2):147-50.
- 10. Kumar M, Singh A, Sidhu KS, Kaur A. Malposition of Subclavian Venous Catheter Leading to Chest Complications. JCDR. 2016;10:16-8.
- 11. Frédéric G, Stephane B, Rigamonti F, Sotiriadis C, Jouannic A, Qanadli SD. Tip malposition of peripherally inserted central catheters: a prospective

randomized controlled trial to compare bedside insertion to fluoroscopically guided placement. Eur Radiol. 2017;27:2843.

Cite this article as: Nasir MI, Gupta R, Gupta S, Attri AK. Mediastinal malposition of catheter after venous cut down. Int Surg J 2018;5:1577-80.